

---

## SPOT DIAGNOSIS (IMAGE GALLERY)

---



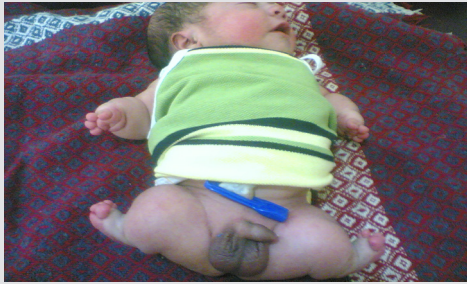

---

### CONGENITAL SKELETAL DEFECT

**Amit R Jain**

*Shree Nursing Home, Gondia, Maharashtra, India.*

---

**Address for Correspondence:** Dr Amit R Jain,  
Shree Nursing Home, Gondia, Maharashtra, India.  
Email: aruljain19@yahoo.co.in

---

A term male child appropriate for gestational age with birth weight of 2.6kg born to a primigravida unregistered 22 years old mother by normal vaginal delivery was found to have the short limbs and shortened toe-like fingers and rudimentary grape like toes. (Figure 1).

#### **What is the diagnosis?**

Grebe`s syndrome. It is a rare autosomal recessive genetic disorder caused by mutation in CDMP1 gene. Children with Grebe syndrome have considerable physical limitations and normal intelligence.

**E-published:** April 2011 . **Art#**23